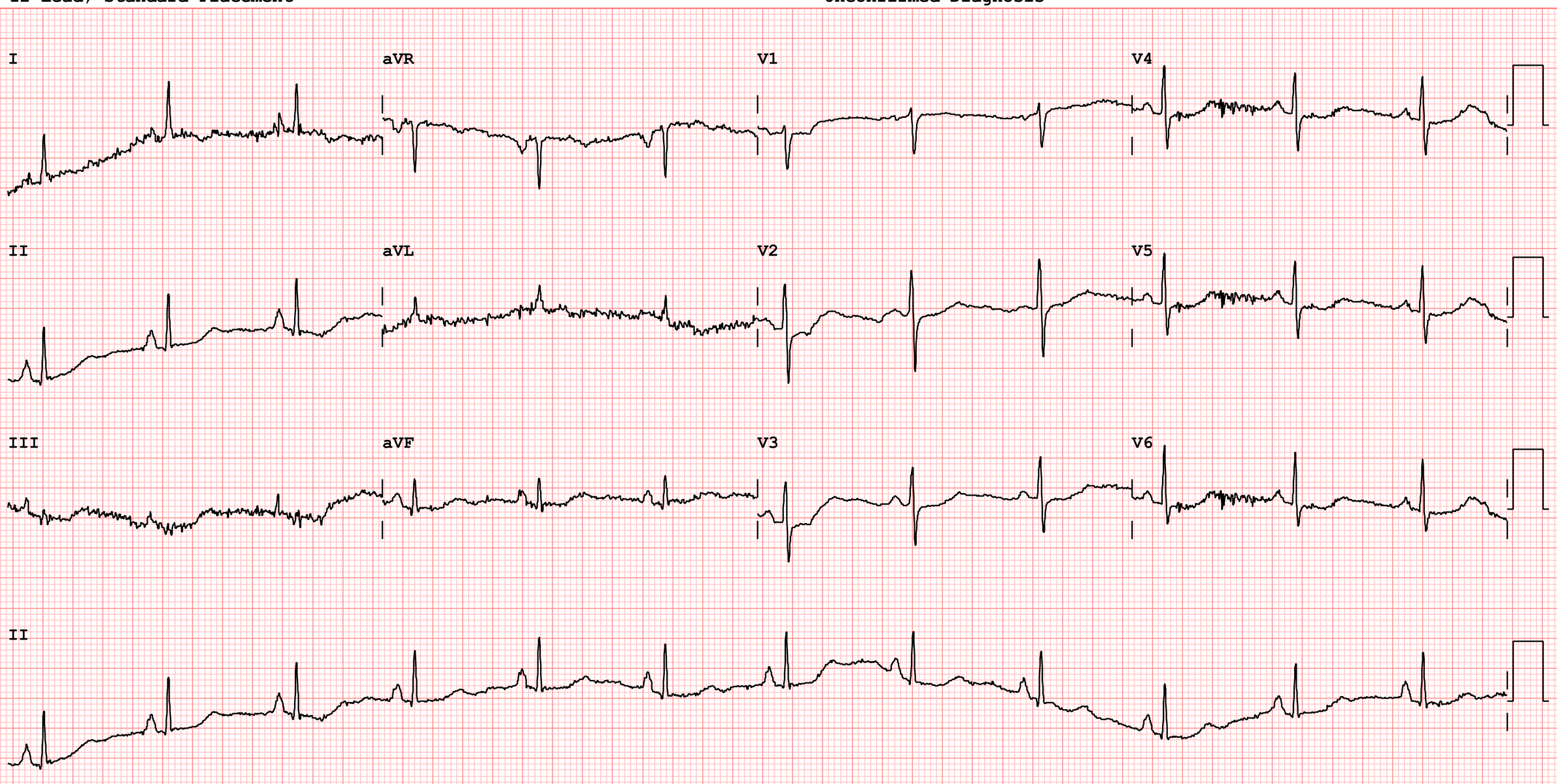
MATETI SHARADHA 26/07/2021 17:12:20

51 Years Female SRINIVASA HEART CENTRE,HNK,WGL.

Rate	71	. SINUS RHYTHM.....normal P axis, V-rate 50- 99
RR	845	. RIGHT ATRIAL ENLARGEMENT.....P>0.25mV 2 lds or<-0.24mV aVR/aVL
PR	139	. NONSPECIFIC INTRAVENTRICULAR CONDUCTION DELAY.....QRSd >115mS, not LBBB/RBBB
QRSD	118	. BORDERLINE REPOLARIZATION ABNORMALITY.....ST dep & abnormal T
QT	425	. BASELINE WANDER IN LEAD(S) I,II,III,aVR,aVL,aVF,V1,V2,V3,V4,V5
QTcB	462	
QTcF	450	
--AXIS--		
P	48	
QRS	18	
T	160	

- ABNORMAL ECG -

12 Lead; Standard Placement Unconfirmed Diagnosis



Device: Speed: 25 mm/sec Limb: 10 mm/mV Chest: 10.0 mm/mV F 60~ 0.15-150 Hz 100B CL P?